

SYSTÈME NEUROLOGIQUE

NEUROLOGICAL SYSTEM

ஏந்தோல் அணுகுமிகுஷன்

QARITARMULU IPPINIARUTIMUULINGAJUT



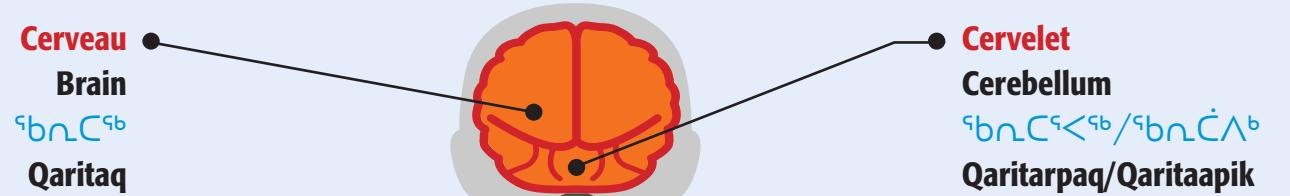

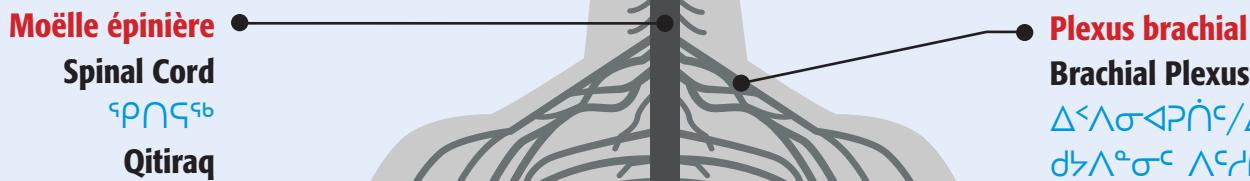

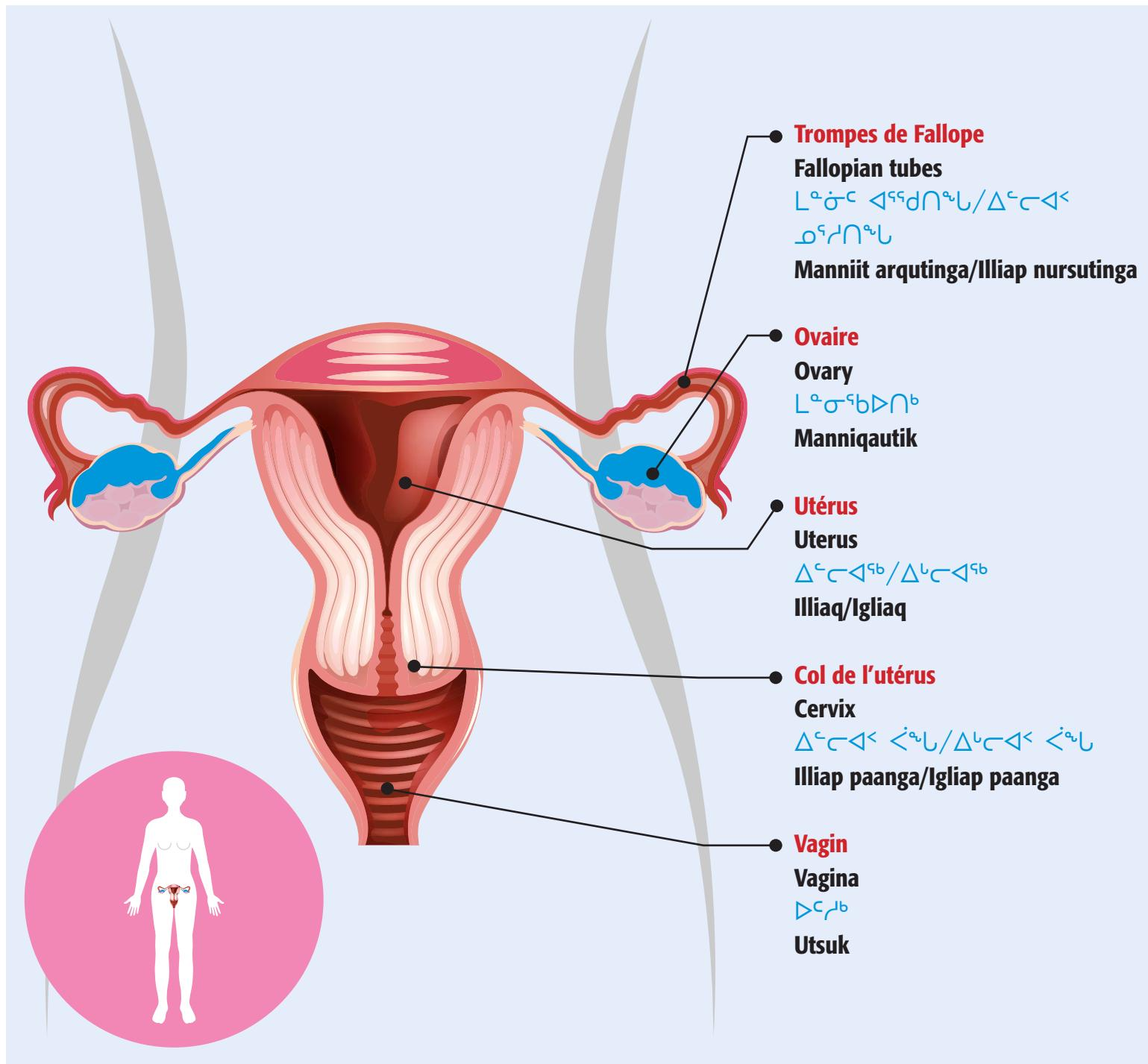

SYSTÈME RESPIRATOIRE RESPIRATORY SYSTEM

> ఫోటోసింప్సన్
PUVANNUULINGAJUT

1

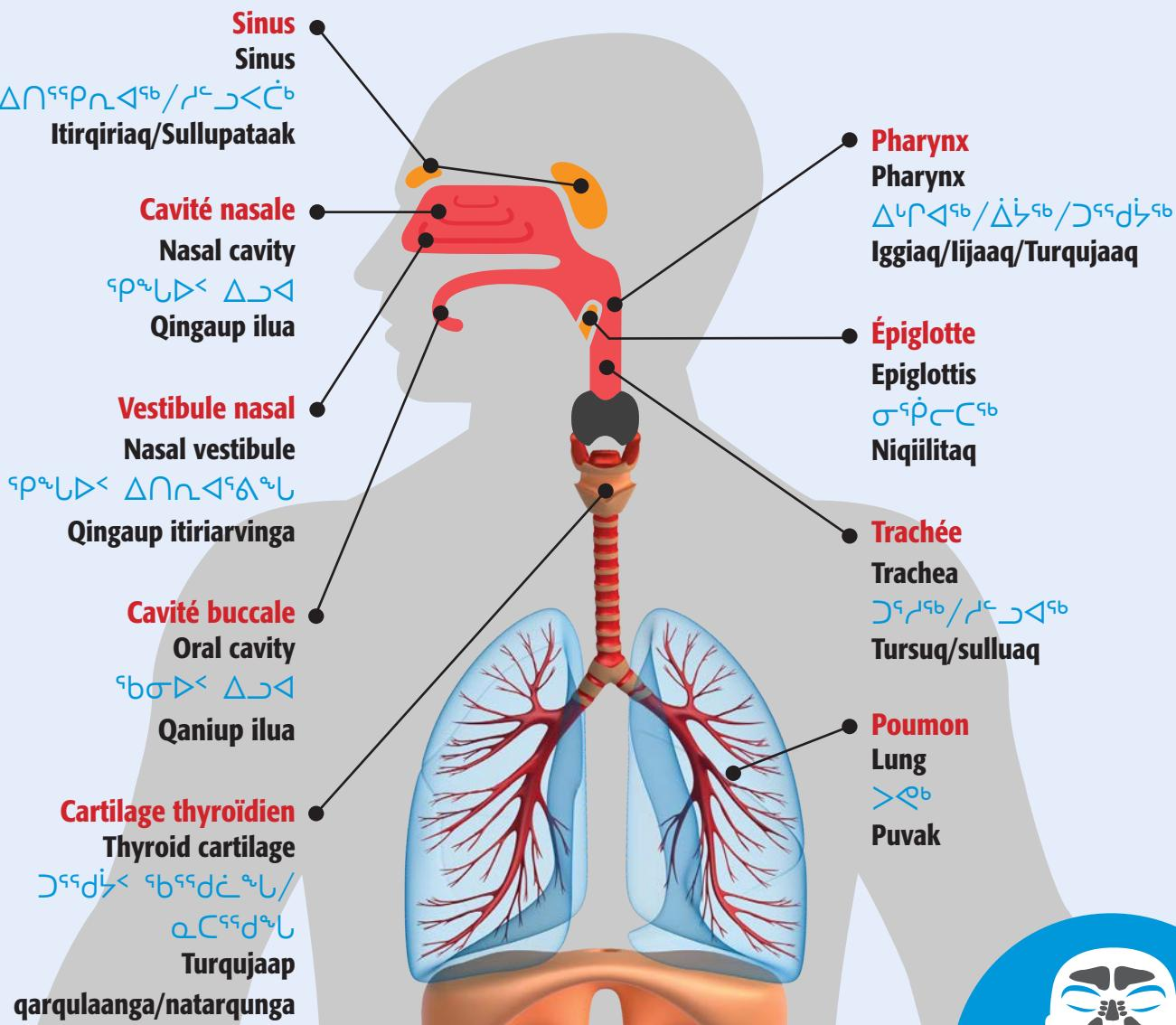

SYSTÈME PULMONAIRE PULMONARY SYSTEM

> ఫోటోసింగ్ PUVANNUULINGAJUT

2





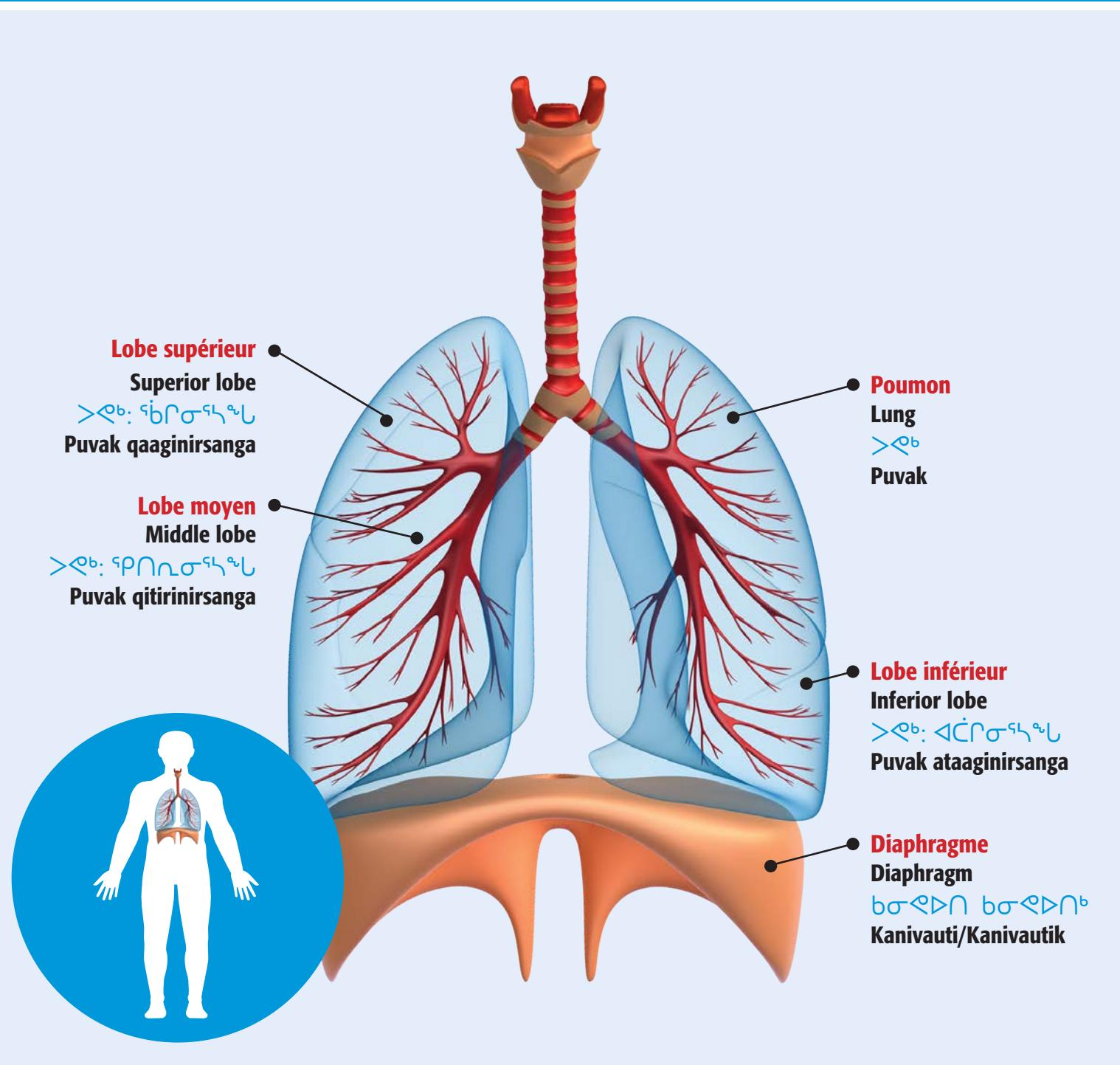

SYSTÈME URINAIRE URINARY SYSTEM

ອບກາຕົວລະບົດ NAKASUMMUULINGAJUT





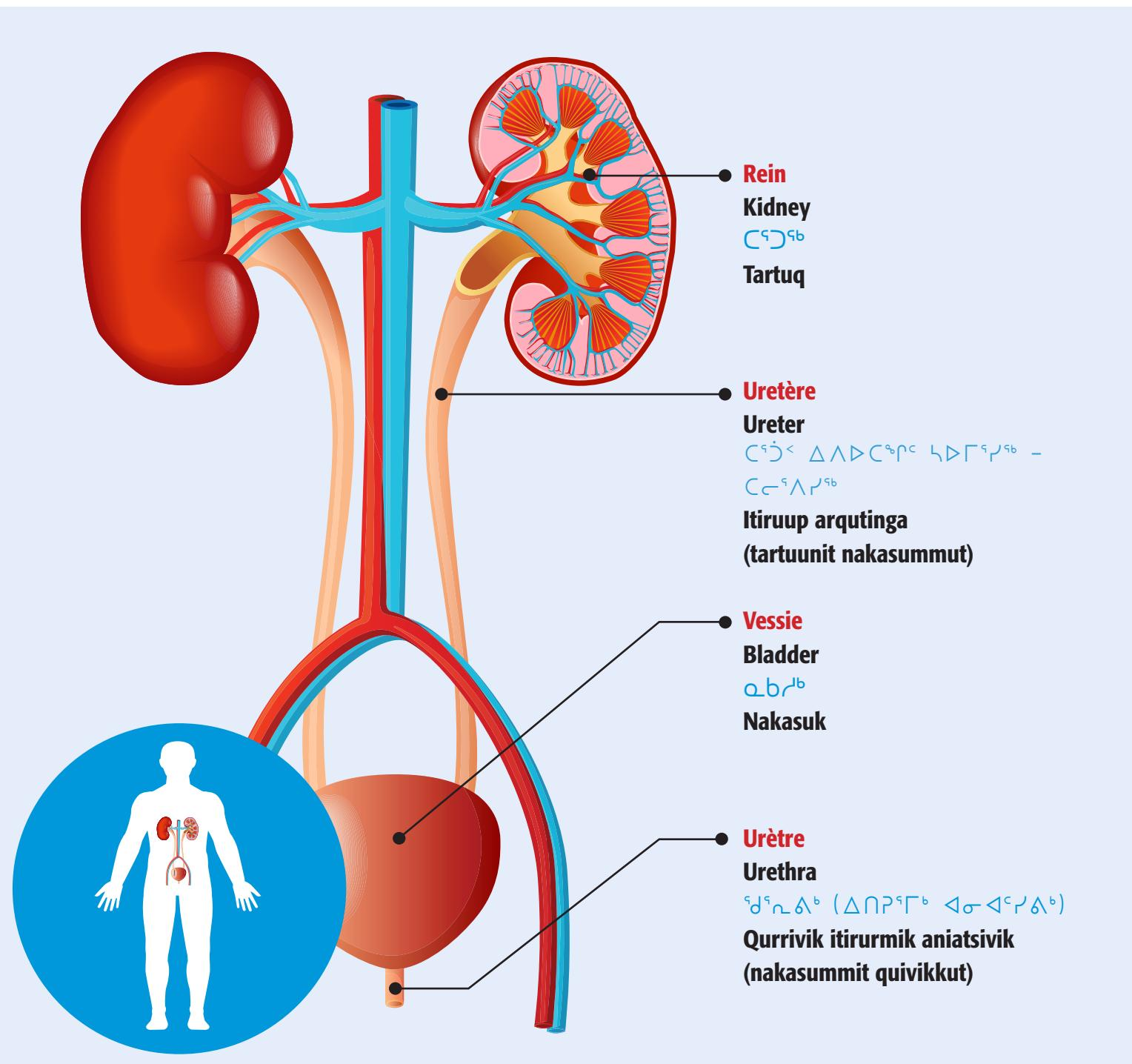

SYSTÈME DIGESTIF DIGESTIVE SYSTEM

NIRIJAVINITTINIK AVITIRITJUTIK





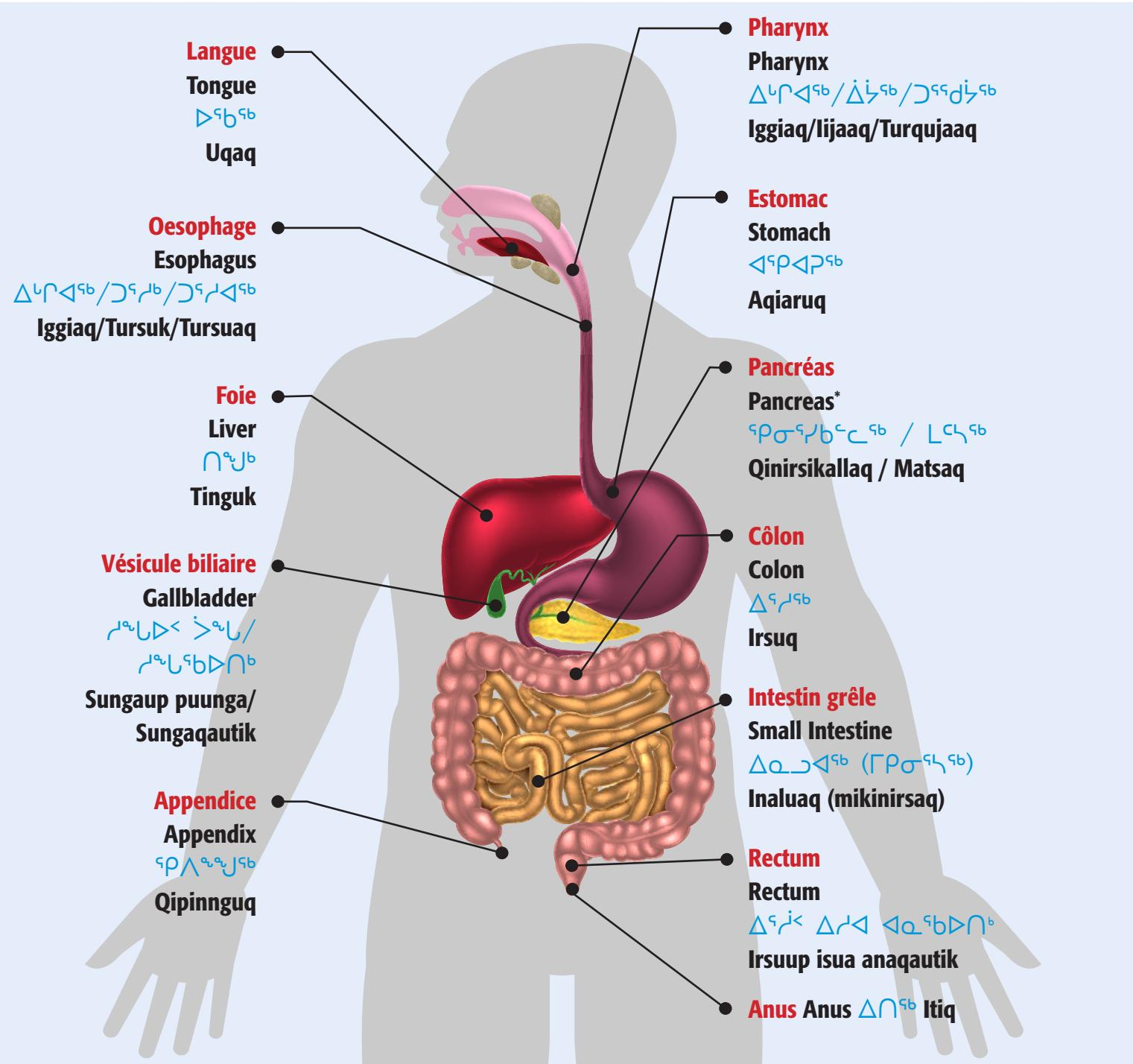

1



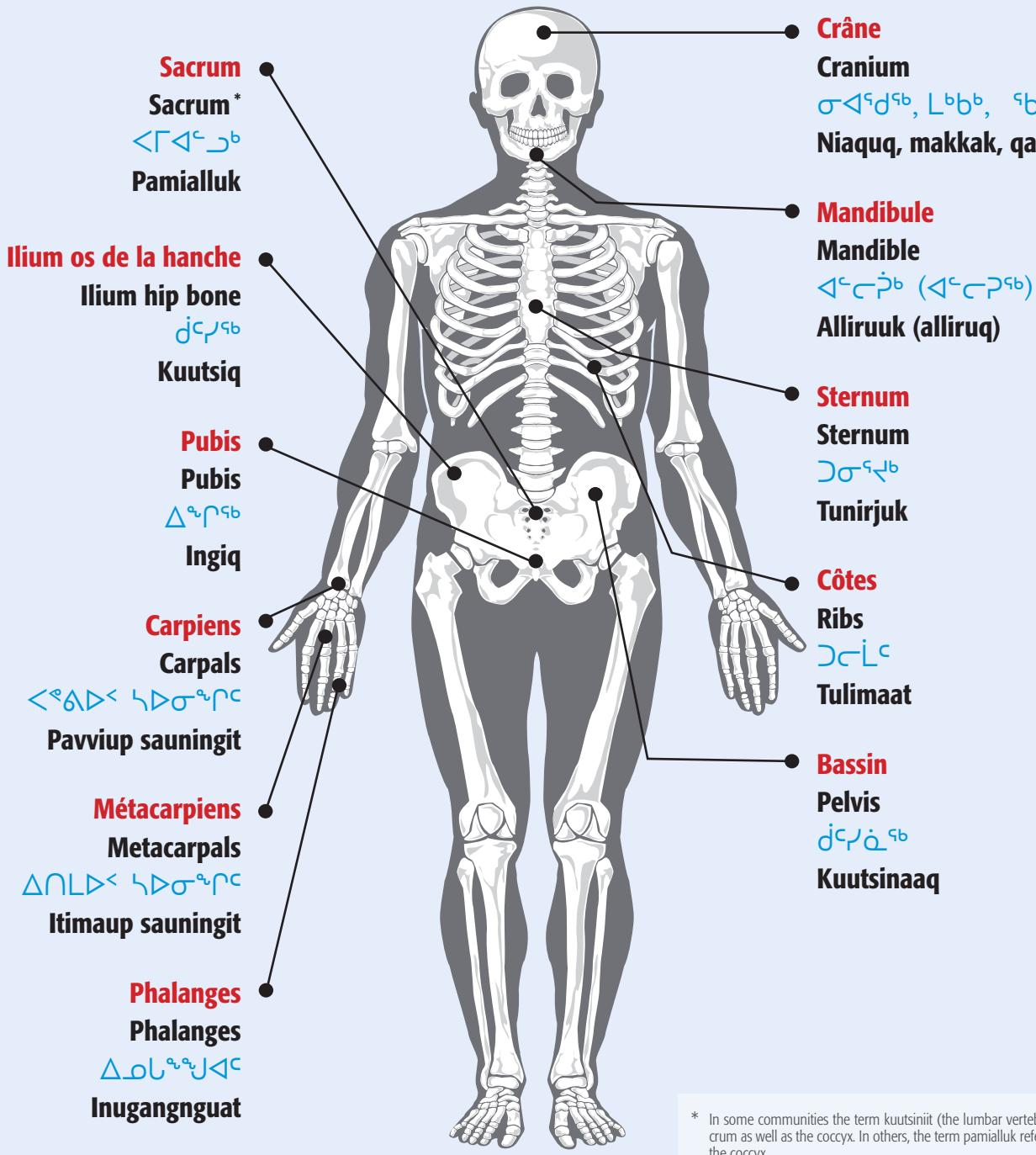

* In some communities the term *kuutsiniit* (the lumbar vertebrae) includes the sacrum as well as the coccyx. In others, the term *pamialluk* refers to the sacrum and the coccyx.



SYSTÈME SQUELETTIQUE SKELETAL SYSTEM

հԴՏԵՔՆԱՐԿ SAUNIRNUULINGAJUT

2



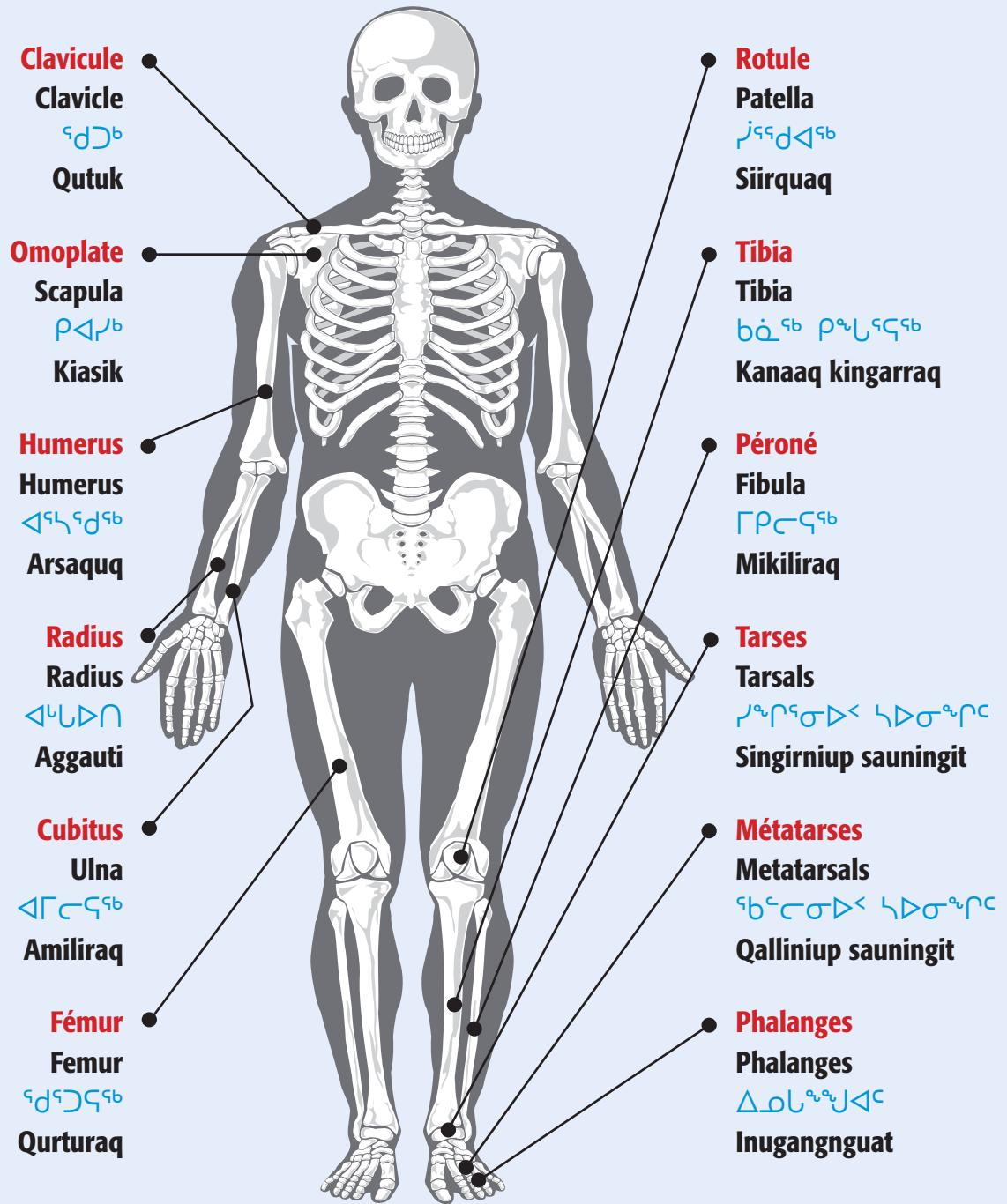

SYSTÈME SQUELETTIQUE SKELETAL SYSTEM ᓄ᜵᜷᜵᜹᜸᜶ ᓄ᜵᜷᜵᜹᜸᜶ SAUNIRNUULINGAJUT

3



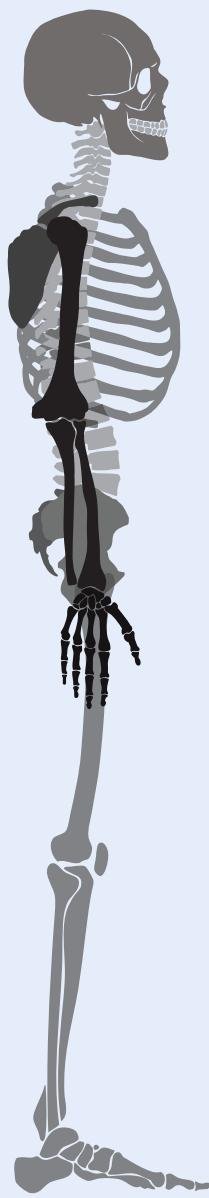

Vue arrière
Back View
ᑐ᜵᜷᜵᜹᜸᜶
Tunuanit



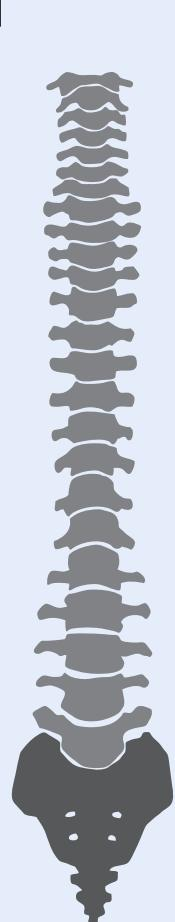

Vue de côté
Side View
ᓄ᜵᜷᜵᜹᜸᜶
Sanirarmit



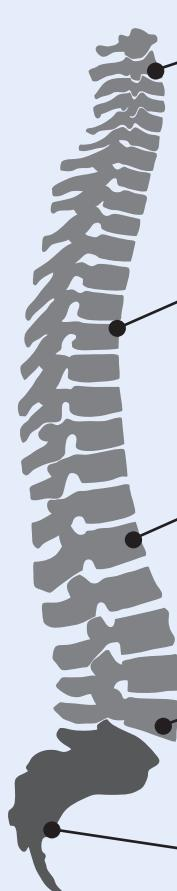

Vertèbre Cervicale
Cervical Vertebrae
᜵᜻᜵᜷᜵᜹᜸᜶ ዳ᜵᜷᜵᜹᜸᜶
Qungisiup Kujapinga

Vertèbre Thoracique
Thoracic Vertebrae
᜵᜻᜵᜷᜵᜹᜸᜶ ዳ᜵᜷᜵᜹᜸᜶
Qimirluup Kujapinga

Vertèbre Lombaire
Lumbar Vertebrae
᜵᜻᜵᜷᜵᜹᜸᜶ ዳ᜵᜷᜵᜹᜸᜶
Kutsiniup Kujapinga

Sacrum*
Sacrum
᜵᜻᜵᜷᜵᜹᜸᜶
Pamialluk

Coccyx
Coccyx
᜵᜻᜵᜷᜵᜹᜸᜶
Pamialluq

* In some communities the term kuutsiniit (the lumbar vertebrae) includes the sacrum as well as the coccyx. In others, the term pamialluk refers to the sacrum and the coccyx.



SYSTÈME ENDOCRINien ENDOCRINE SYSTEM

内分泌系统

QINIRSIIT





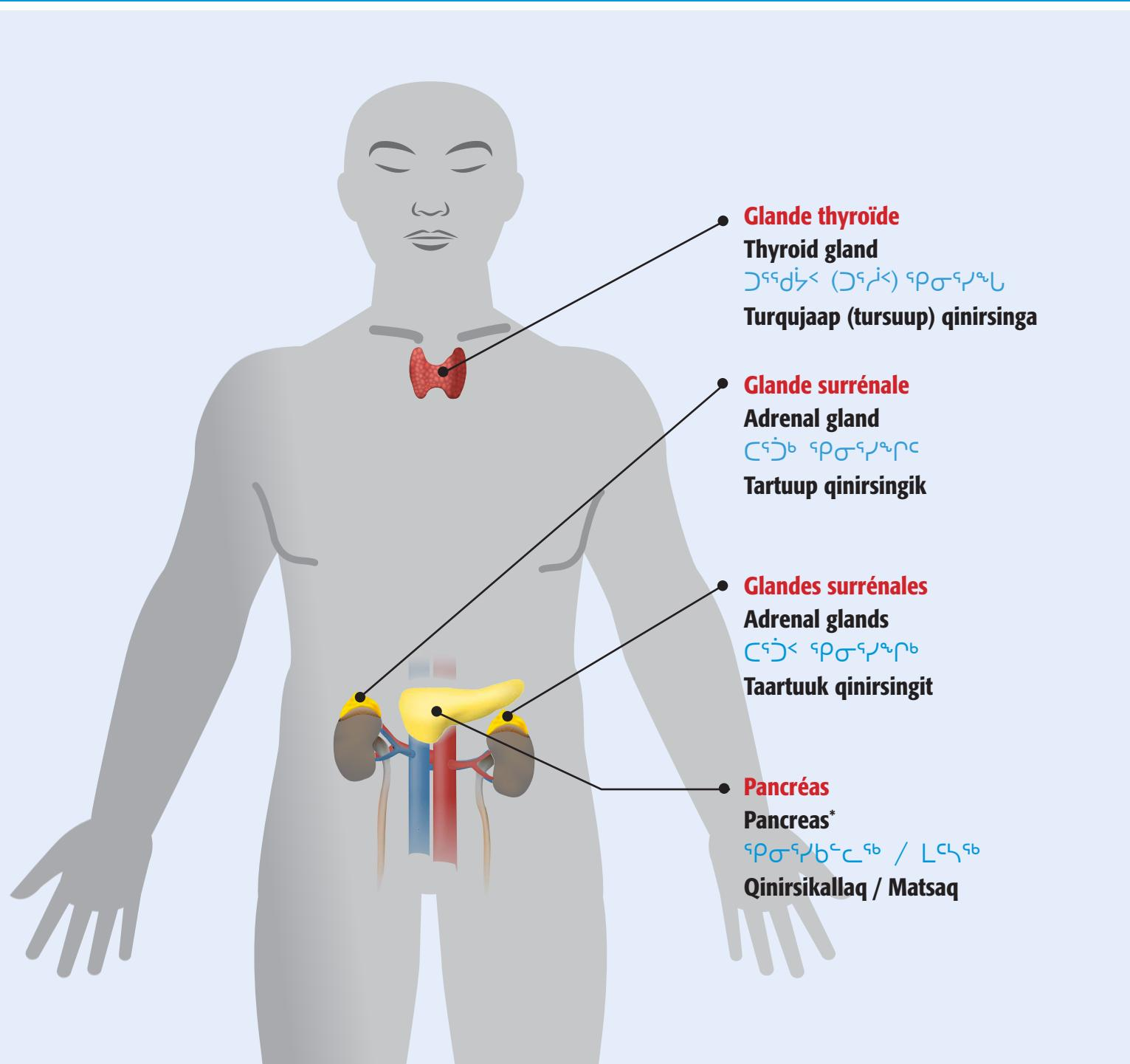

PARTIES DU CORPS (Vue devant) **GENERAL BODY PARTS** (Front View)

1





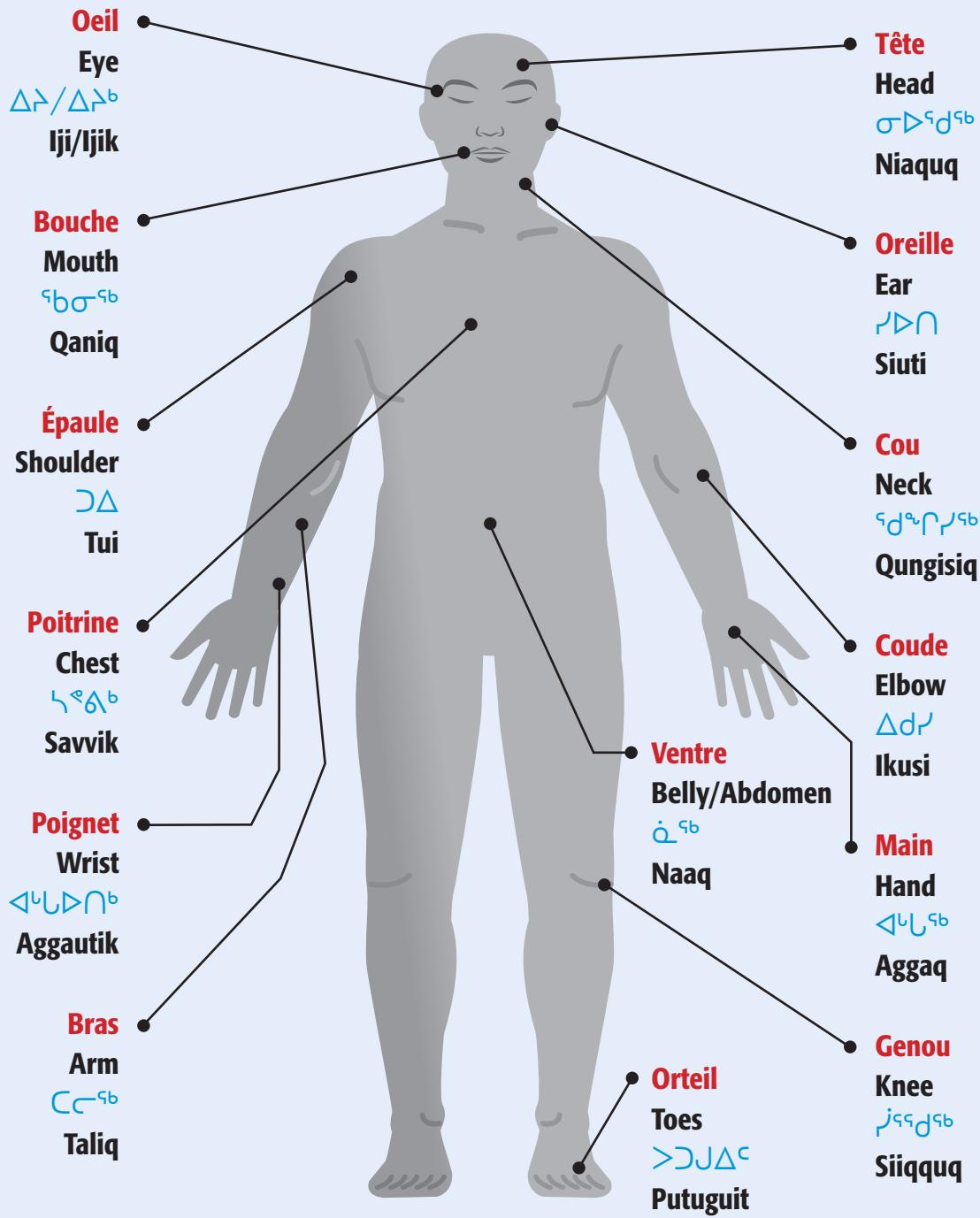

PARTIES DU CORPS (Vue arrière)

GENERAL BODY PARTS (Back View)

በጥናት ተፈጻሚ

TIMIMIITUT (Tunuanit)

2

